Giemsa festett cervix kenetek

Dr Filinger János szíveségéből a
Országos Korányi TBC és
Pulmonológiai Intézet archívumából

P4

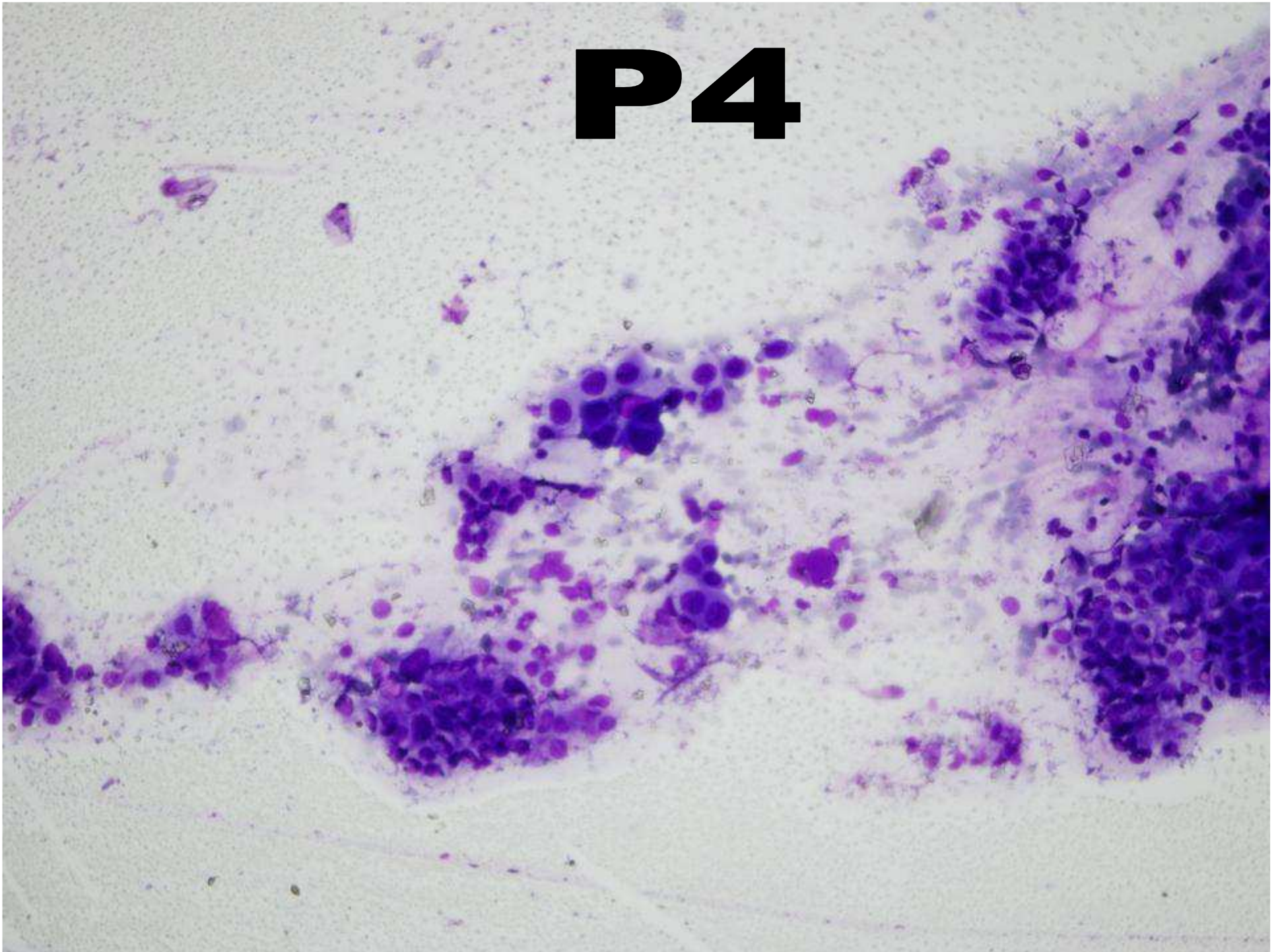

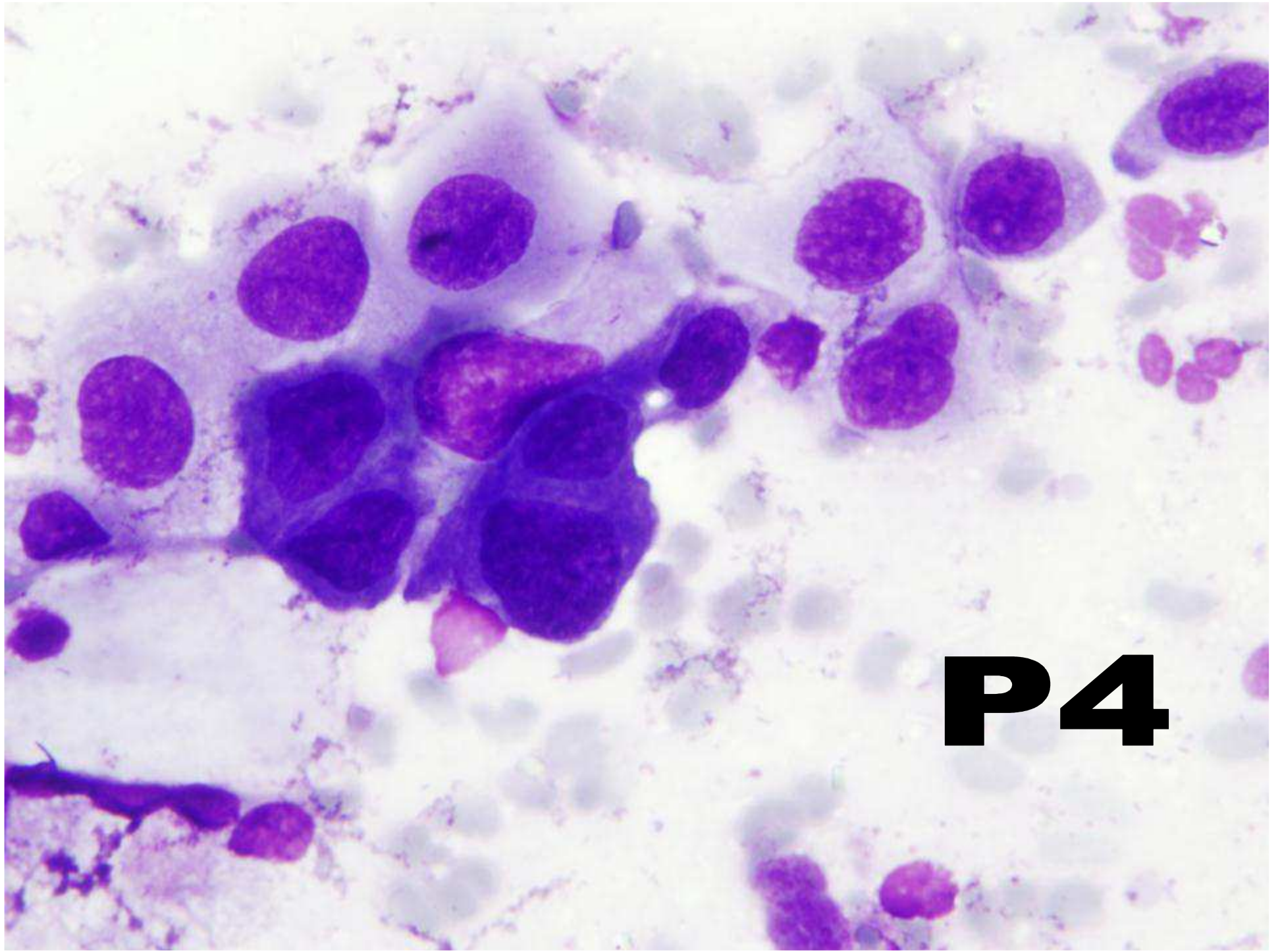

P4



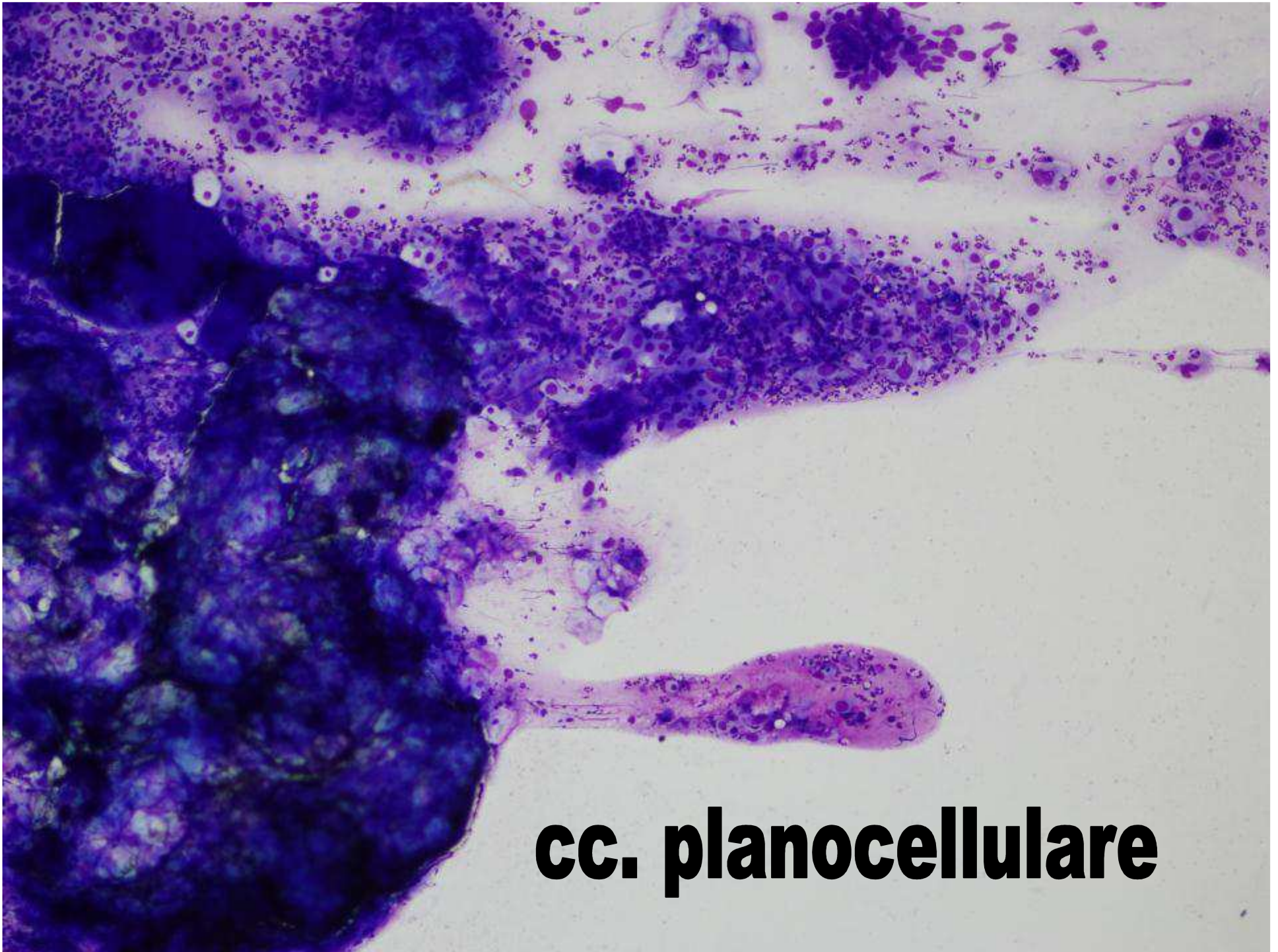

cc. planocellulare



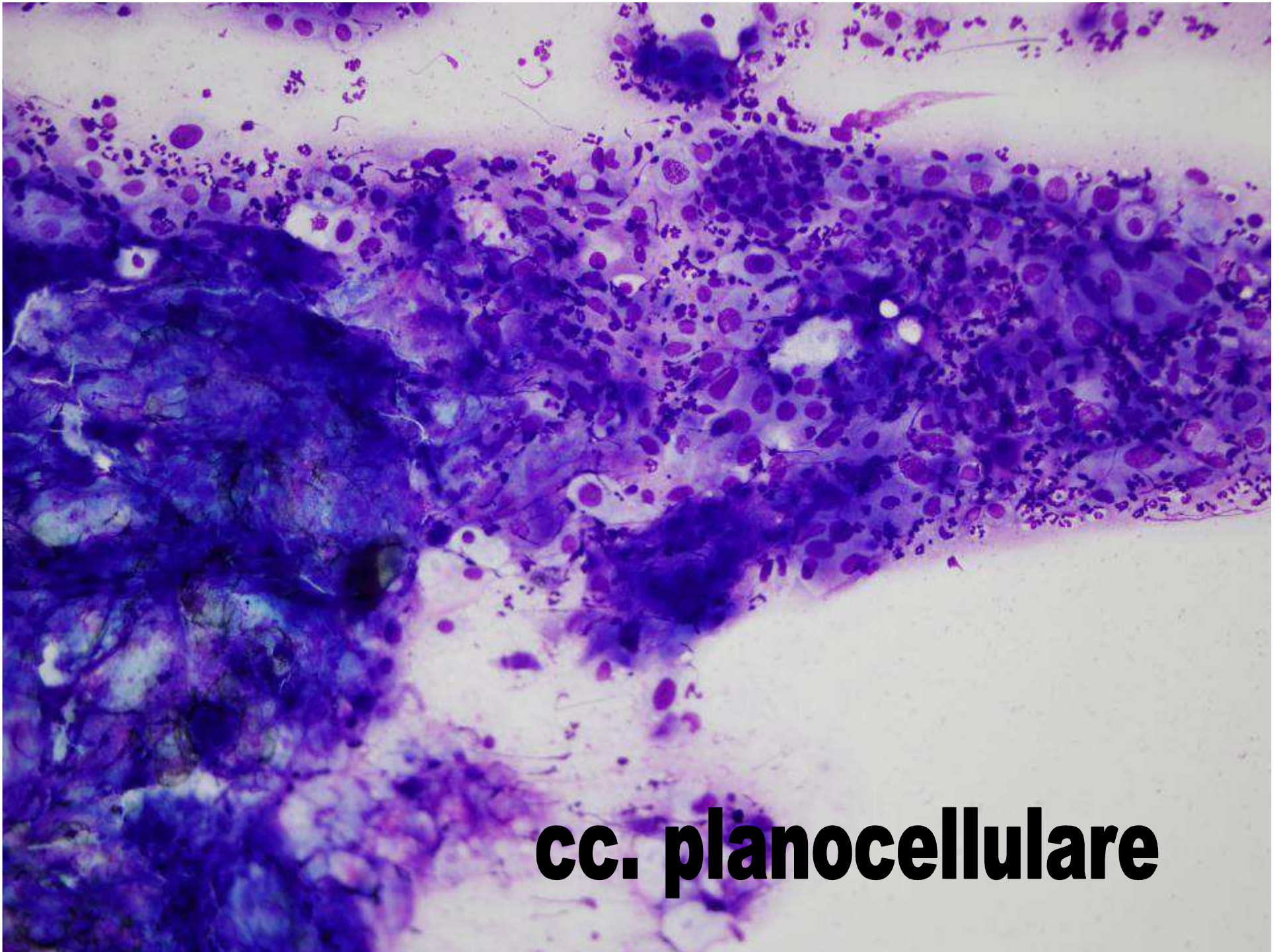

cc. planocellulare



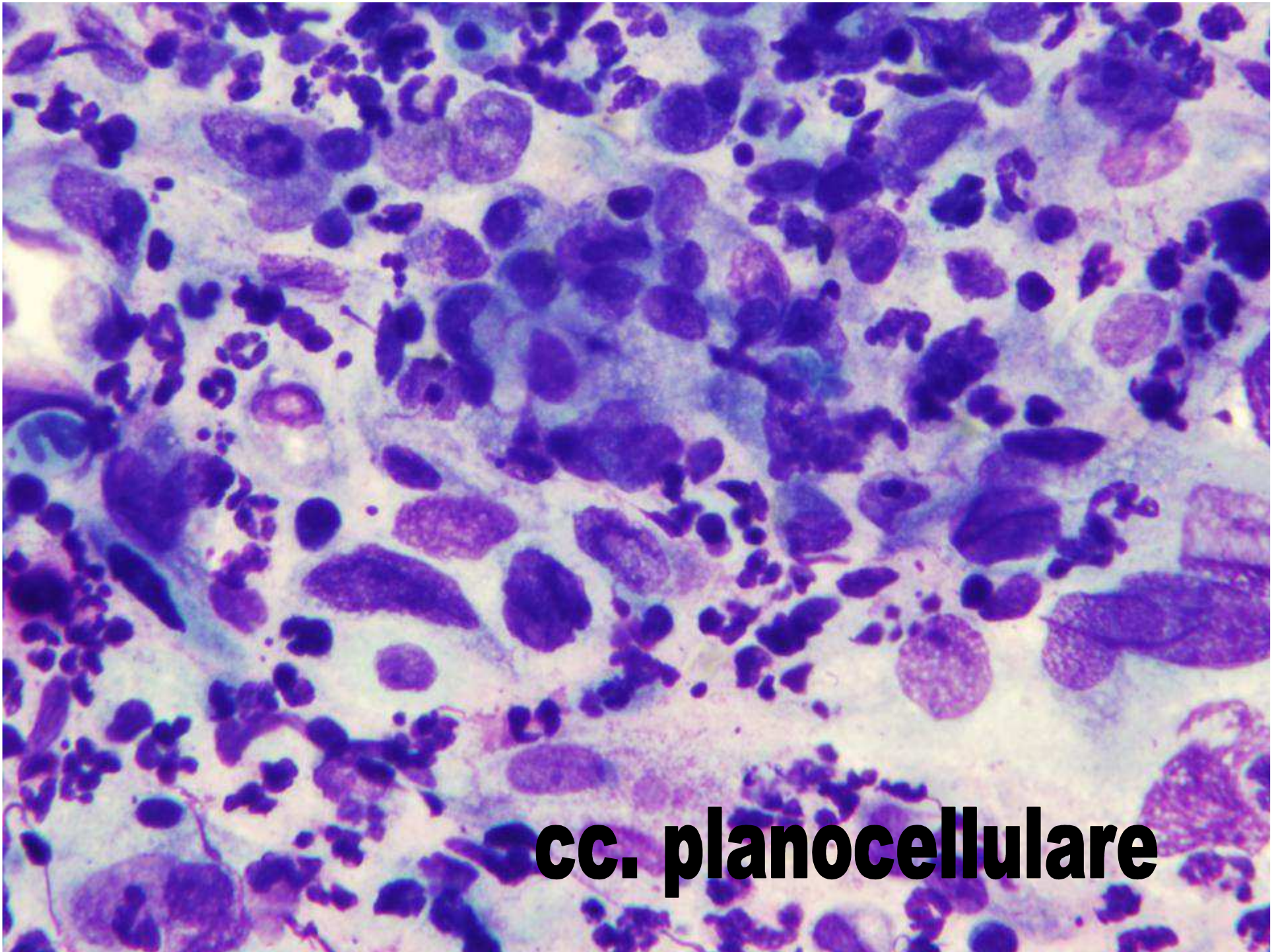

cc. planocellulare



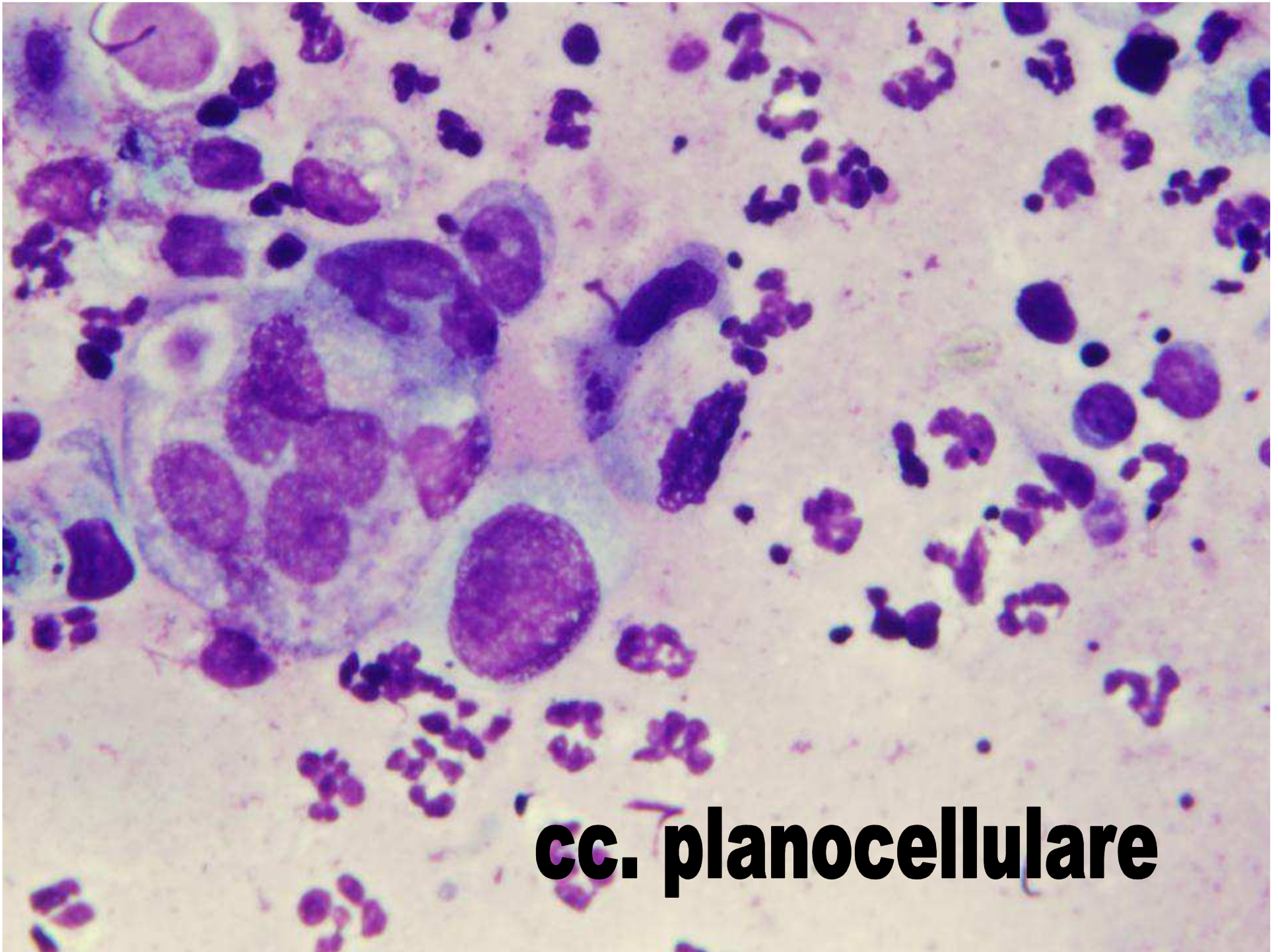

cc. planocellulare



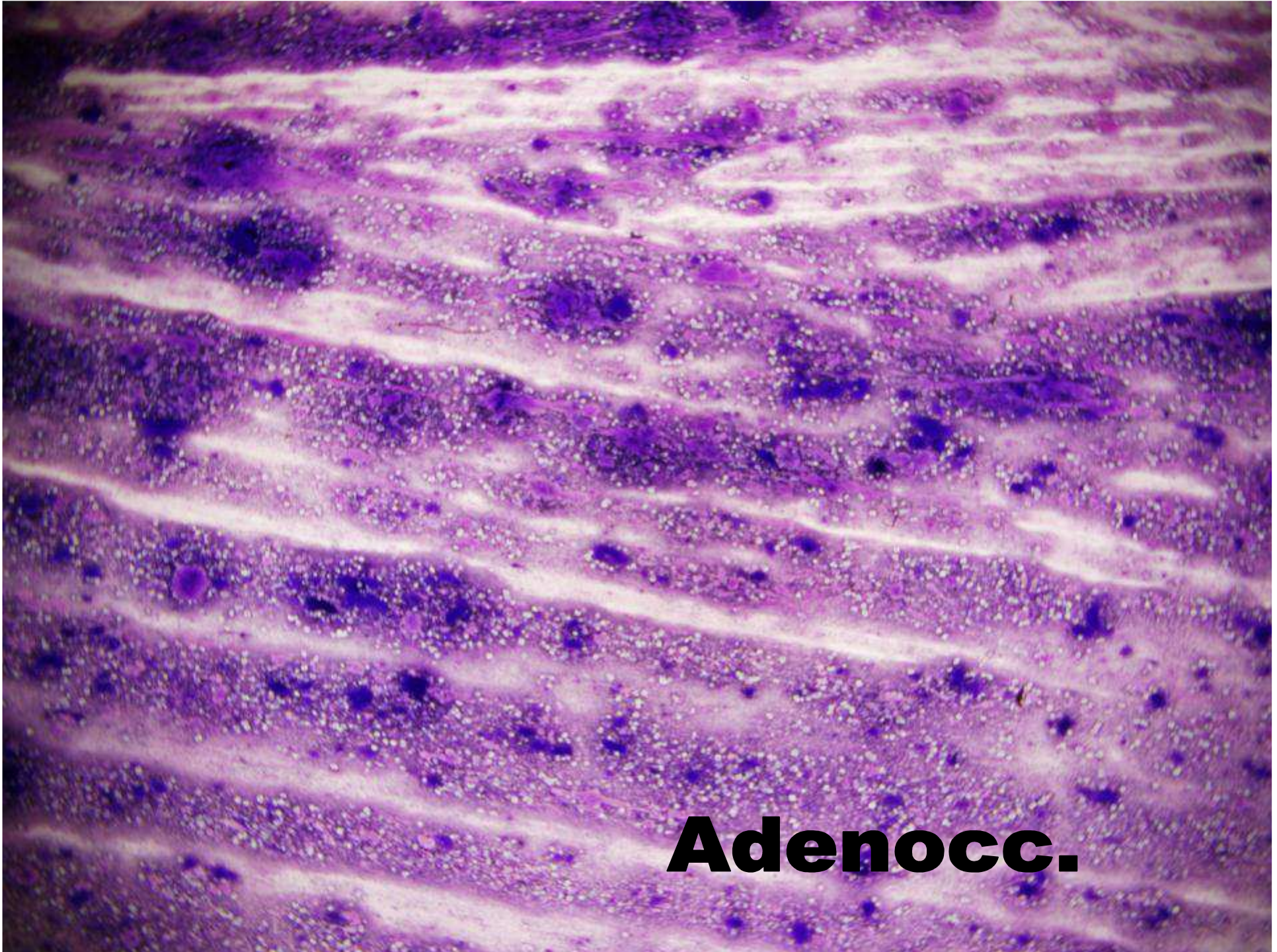

Adenocc.



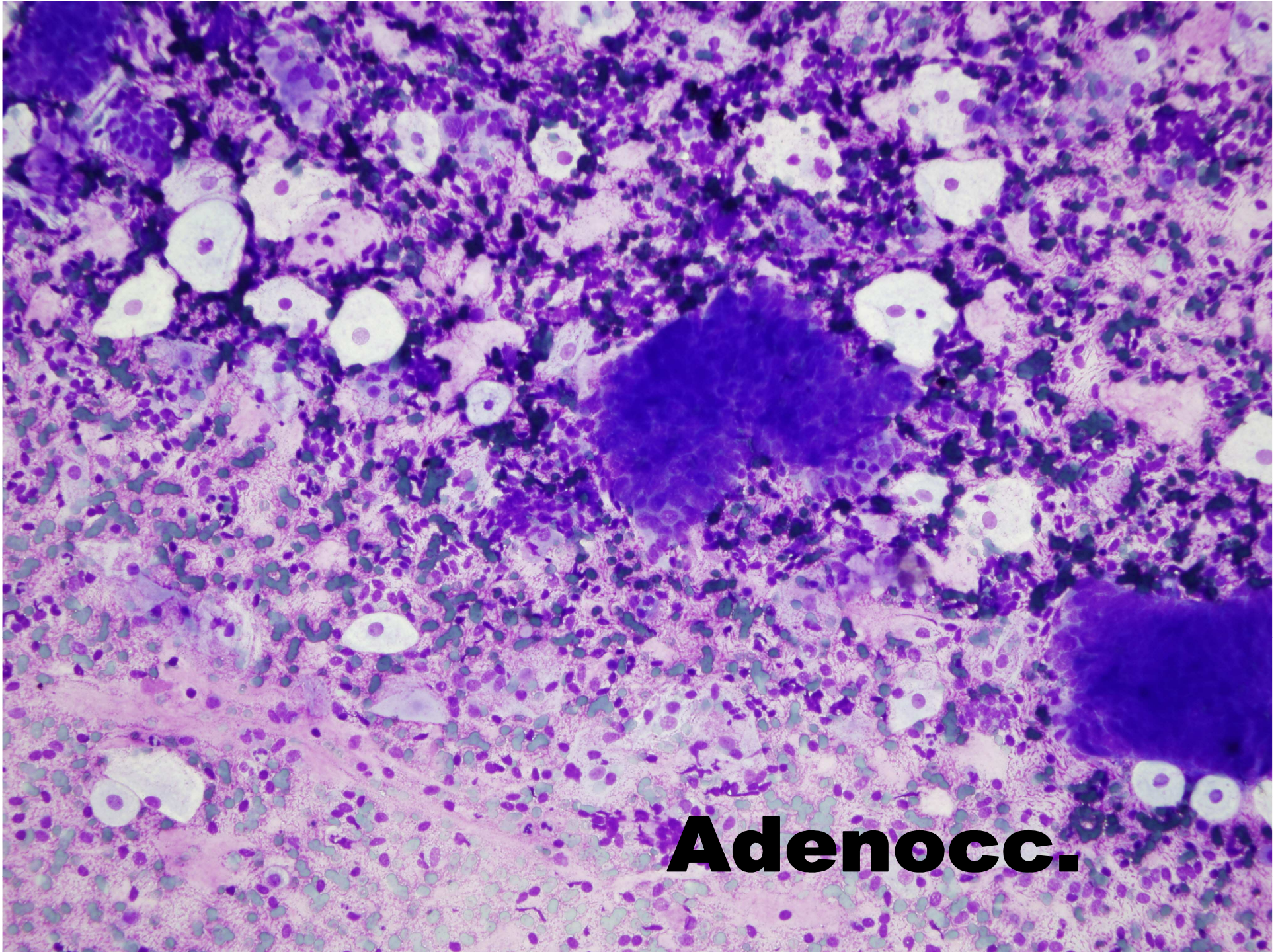

Adenocc.



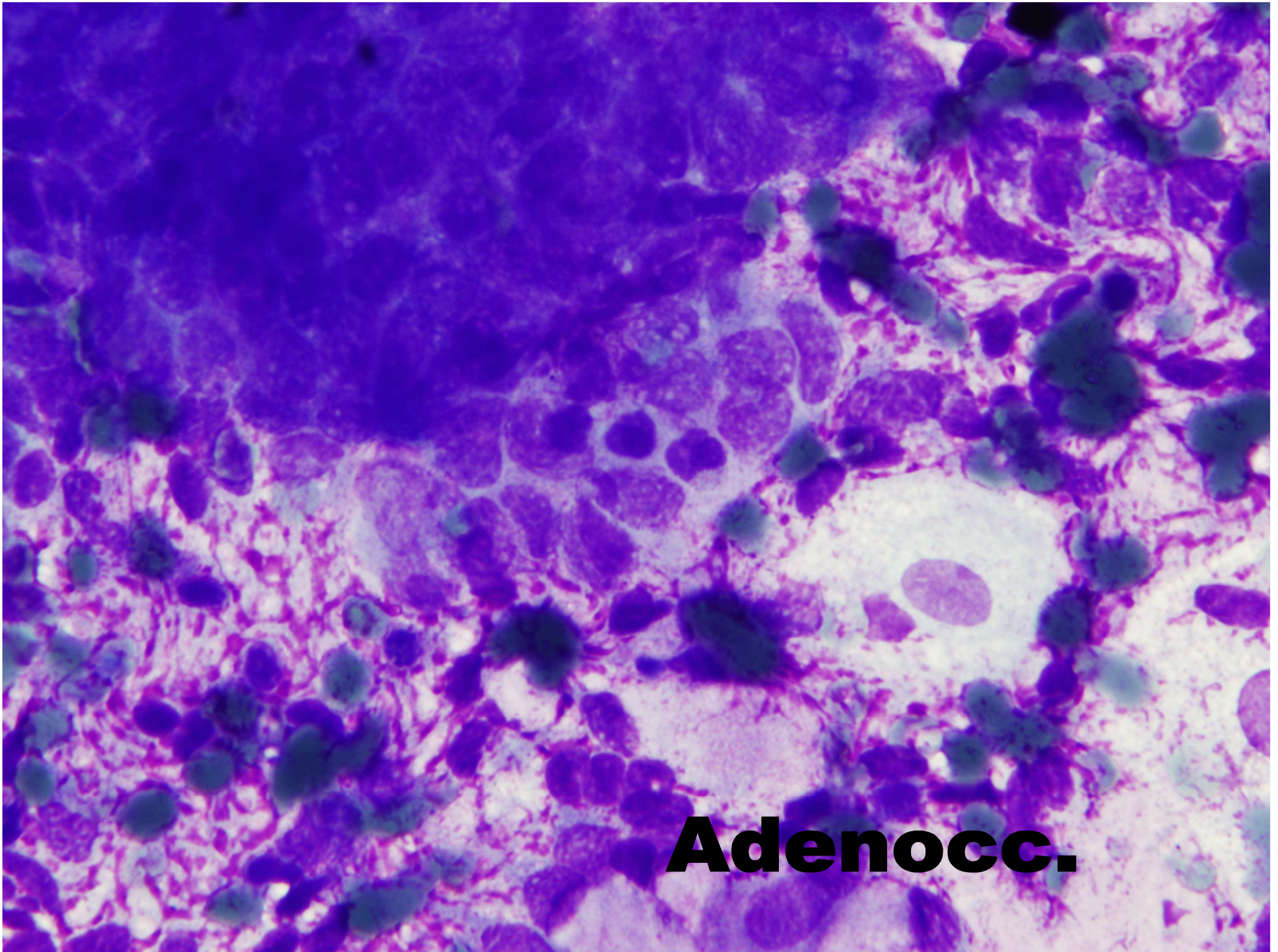

Adenocc.



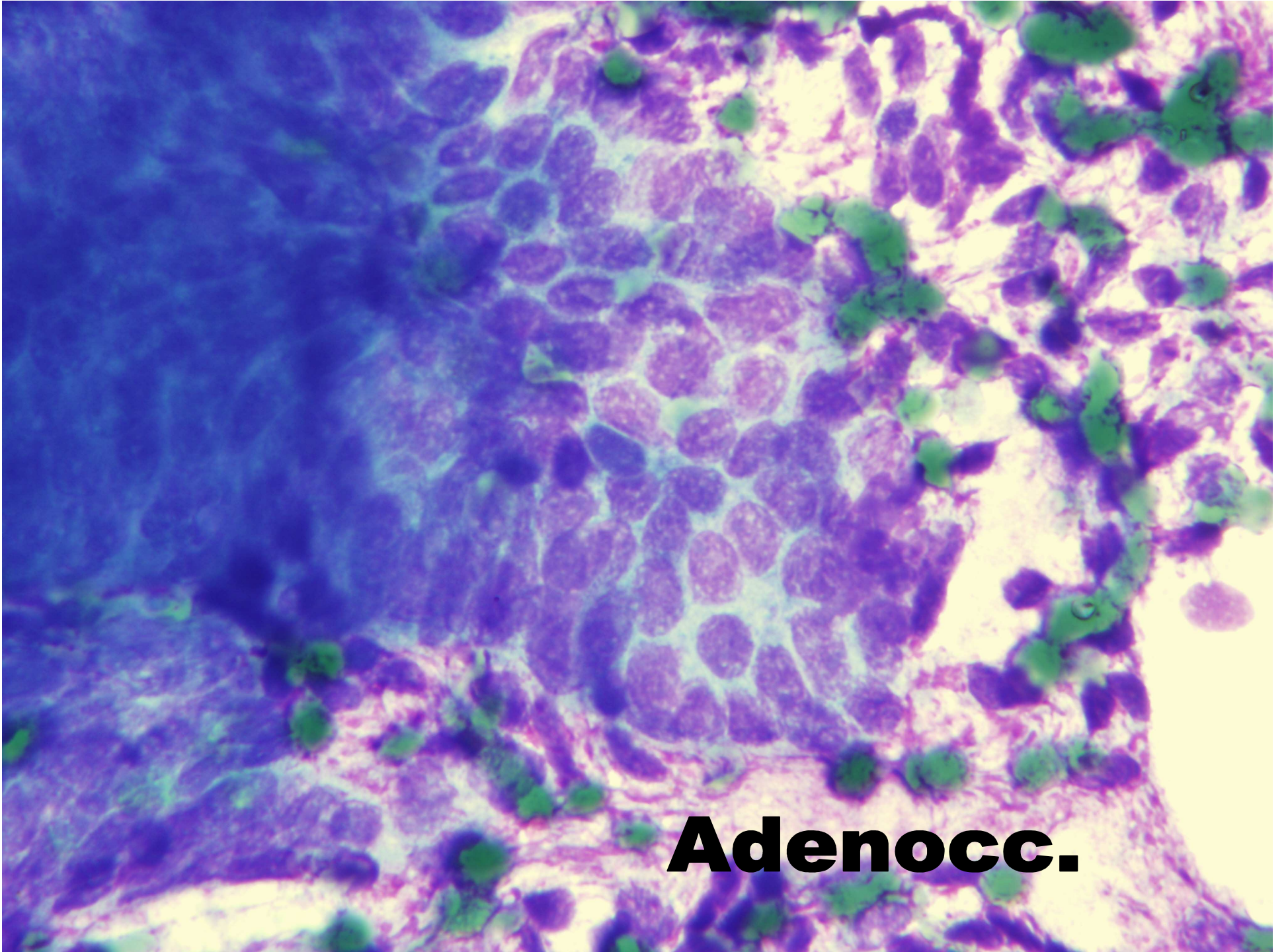

Adenoccc.